Schéma #1

Coupe sagittale médiane du système génital de la femme

Organes genitaux internes de la femme.





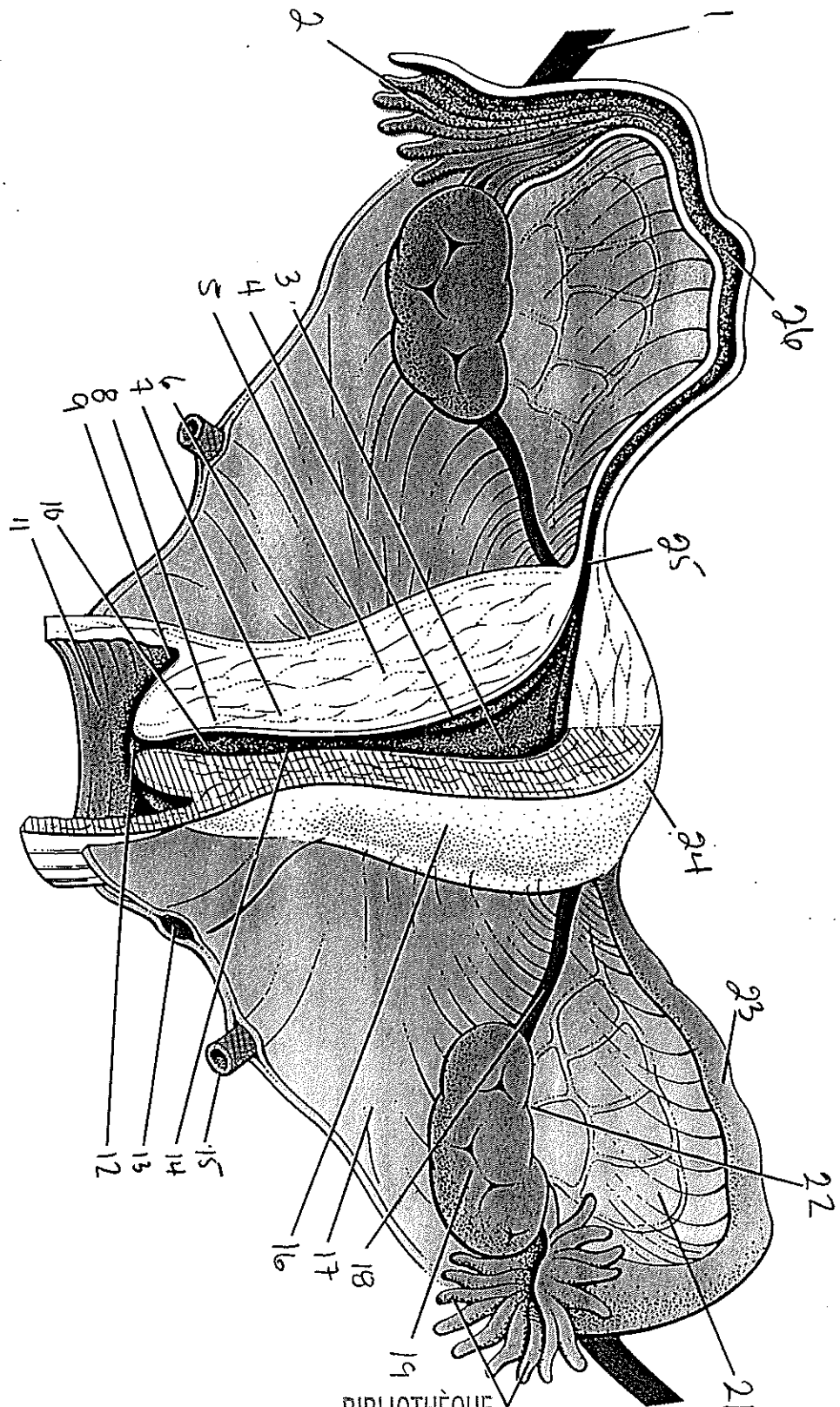

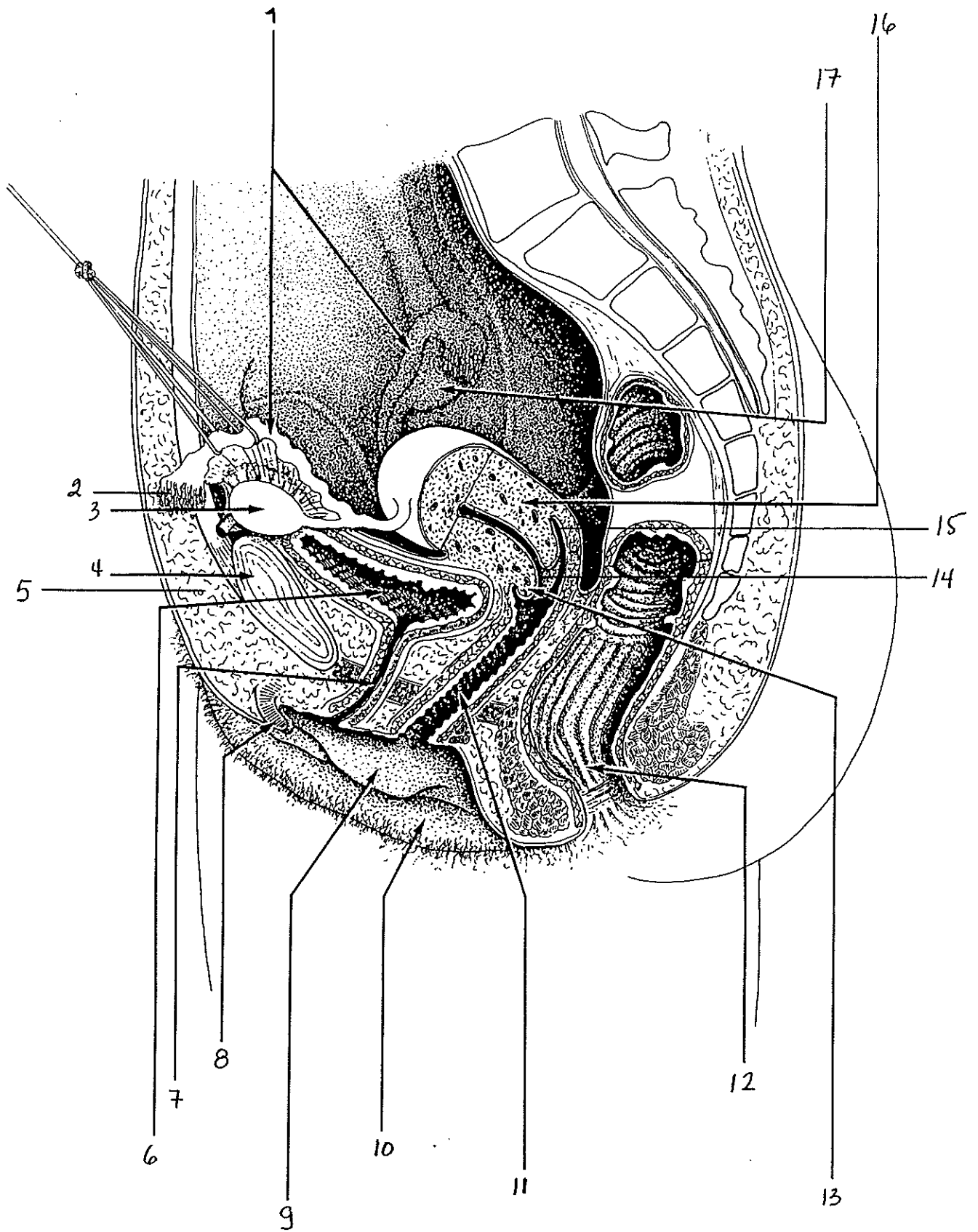

Coupe Sagittale médiane du bassin de la Femme



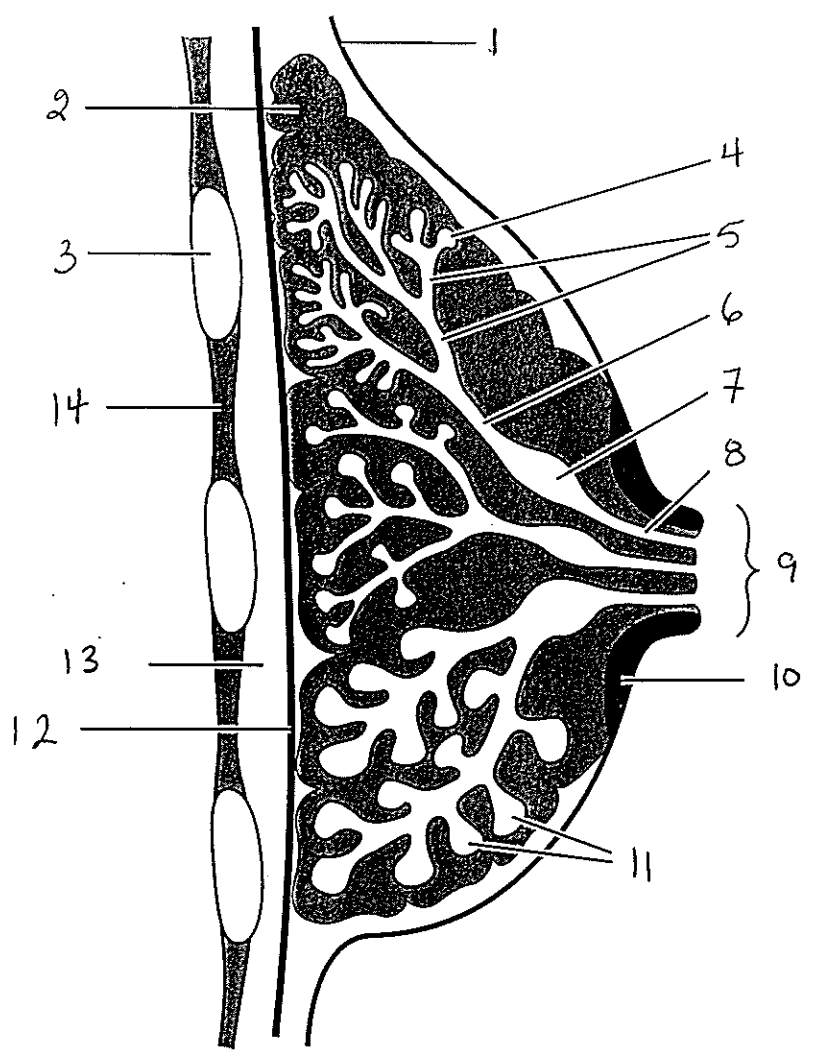

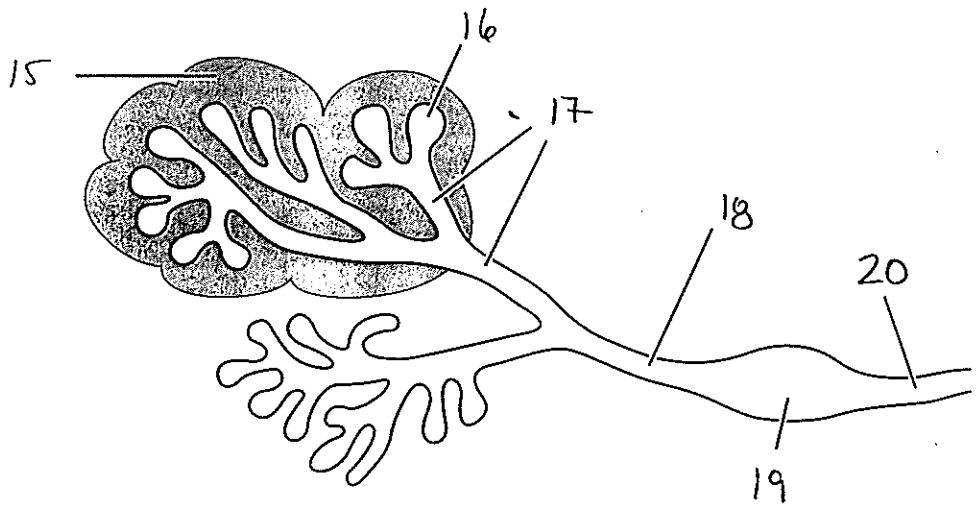

Coupe sagittale d'un sein + conduits.