BIBLIOTHÈQUE  
 CÉGEP BEAUCE-APPALACHES  
 Coupe sagittale médiane de la cavité orale et pharyng



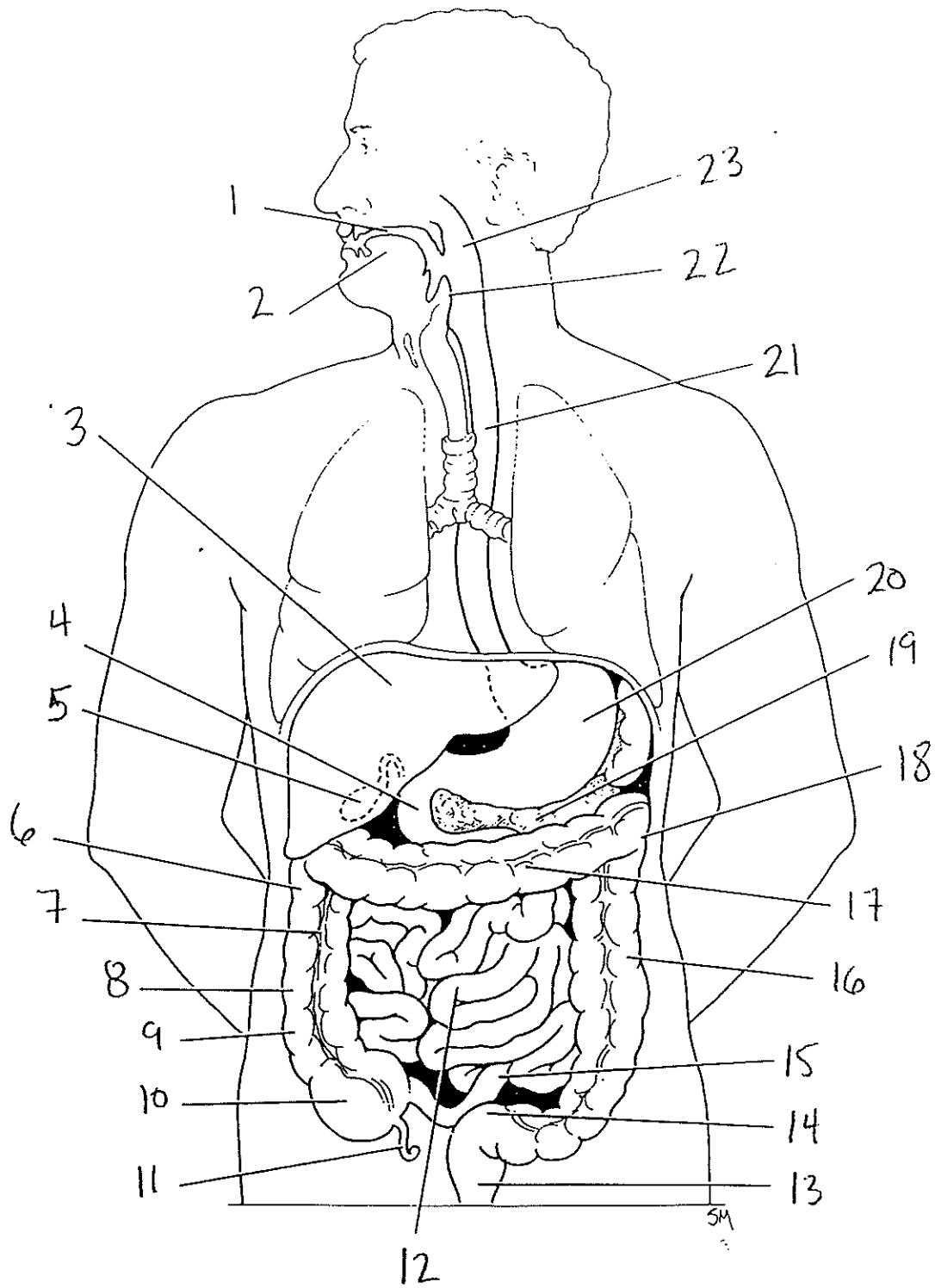

Le système digestif

BIBLIOTHÈQUE  
CÉGEP BEAUGE-APPALACHES

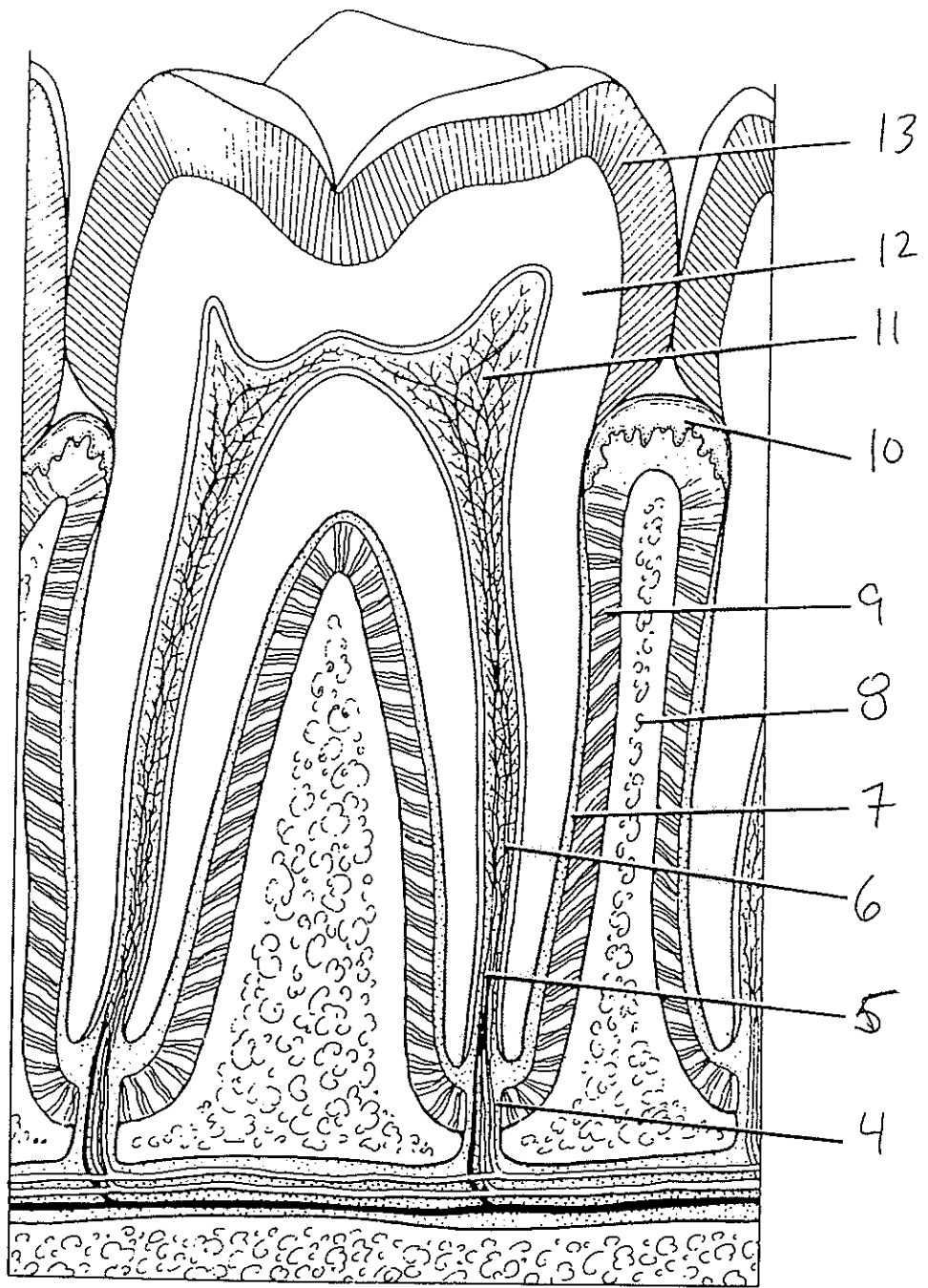

BIBLIOTHÈQUE  
CÉGEP BEAUCE-APPALACHES

La dent

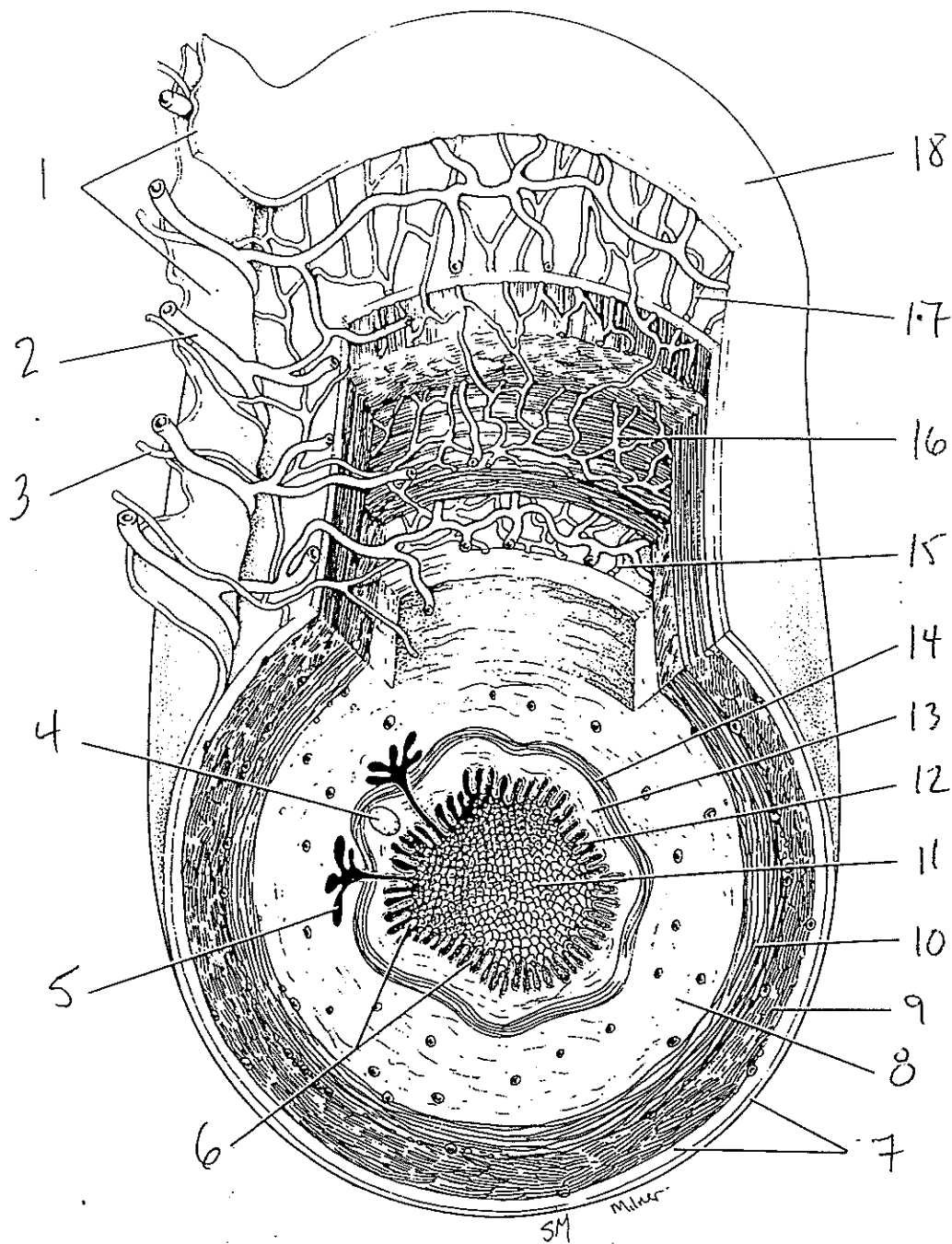

Structures principales de la paroi du tube digestif.



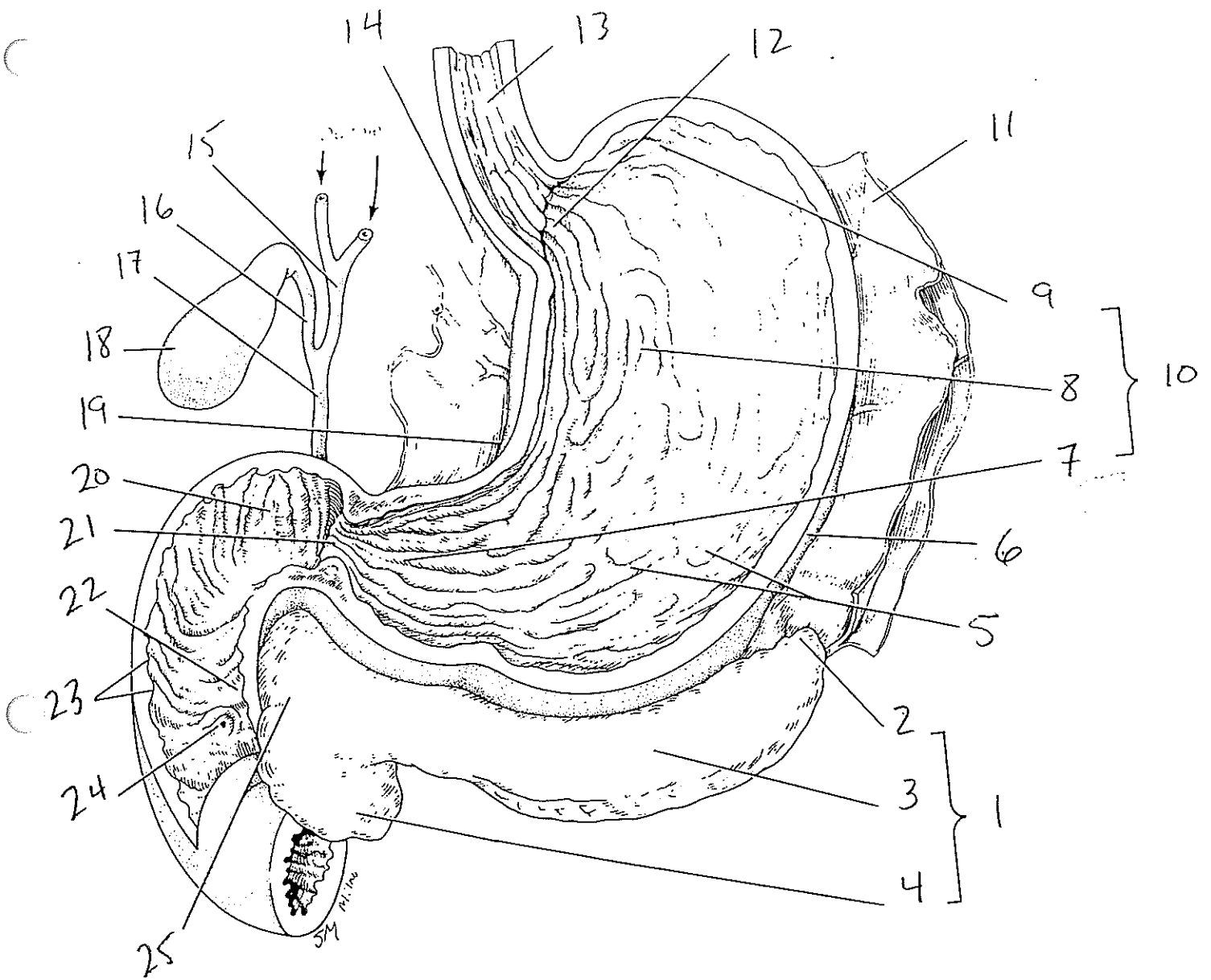

Estomac

BIBLIOTHÈQUE  
CÉGEP BEAUCE-APPALACHES



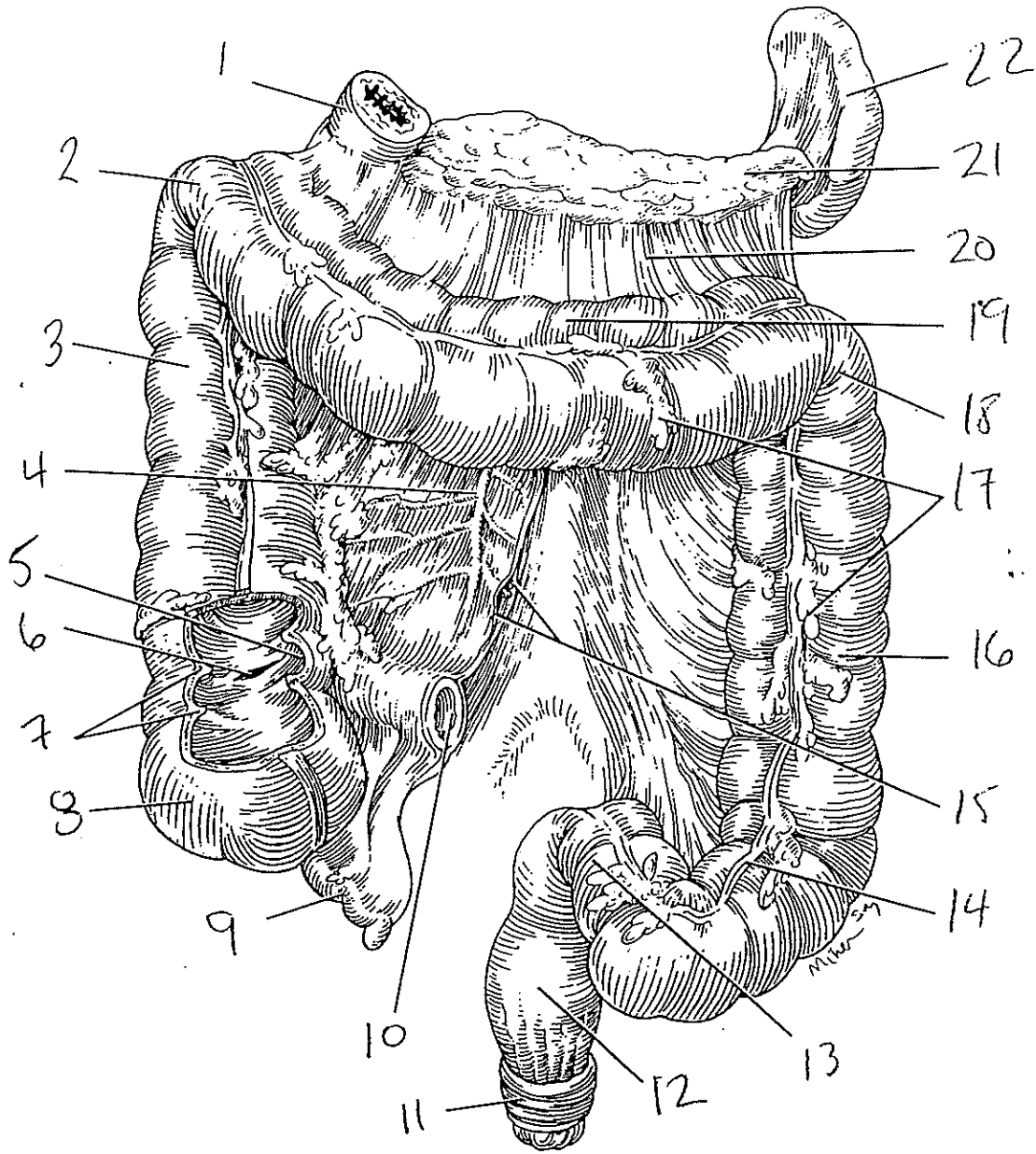

Gros Intestin